



POSTER PRESENTATIONS

Posters are to be created in the form of a 5 Slide PowerPoint Presentation (Total Slides - including title slide, aims/study design, results, discussion and conclusions **MUST NOT EXCEED 5 slides**). Please **DO NOT** include videos, transitions, animations, voice over etc. These presentations should be converted to a PDF file and be available for emailing and ONLINE display (viewing on your personal mobile device or PC). Detailed instructions will follow.

- Link for uploading posters: <https://iapscon2023.com/poster/uploadPdfCreate>
- Add this note: in case of difficulty in uploading the poster, please contact **ABHIJIT KULKARNI** on **7058999777**

CONSULTANT SESSION

Sl. No.	Abstract/Code No.	Title of the Abstract	Presenter's Details
1.	169 T	Could He Eat Finally? - A Scary Tale of An Esophagus	Jegadeesh Sundaram Prakash Agarwal, Madhu R, Selvapriya, Apurva Arora <i>Sri Ramachandra Institute Of Higher Education And Research, Chennai, Tamilnadu</i>
2.	175 T	Foreign bodies in bronchus : A single institute experience	Purva Nirlesh Kothari Rakesh S Joshi, Jaishri Ramji, Aniz Ratani <i>BJ Medical College, Ahmedabad, Gujarat</i>
3.	72 H	Innovatively crafted Polyglycolic Acid (Vicryl) Mesh for making hepatic snood as a savior for badly lacerated left lobe of Liver in a child with Blunt Trauma to Abdomen	Simmi K Ratan Nitin Jain, Sujoy Neogi, Nitesh Kumar Sharma, Rajib Bora, Deepak Goel <i>Maulana Azad Medical College, Delhi</i>
4.	26 G	A rare presentation of a Mesenteric cyst causing volvulus in a malrotated intestine: A case report	Purva Nirlesh Kothari Jaishri Ramji, Rakesh S Joshi <i>BJ Medical College, Ahmedabad, Gujarat</i>
5.	41 G	Rare case of massive lower gastrointestinal bleed in infant	Atul Kumar Meena Pinaki R. Debnath, Amita Sen, Shalu Shah, Tanmay Anand, Rishabh Patel, Bhanu Khokhar, Babita Chhetri, A L Shabnoor, Supriya Kumari <i>Atal Bihari Vajpayee Institute Of Medical Sciences & Ram Manohar Lohia Hospital, New Delhi</i>
6.	251 O	Uterine cavity embryonal rhabdomyosarcoma in a pre-school girl	Pradeep Kajal Pradeep Kajal <i>Pt BDS PGIMSS, Rohtak, Haryana</i>



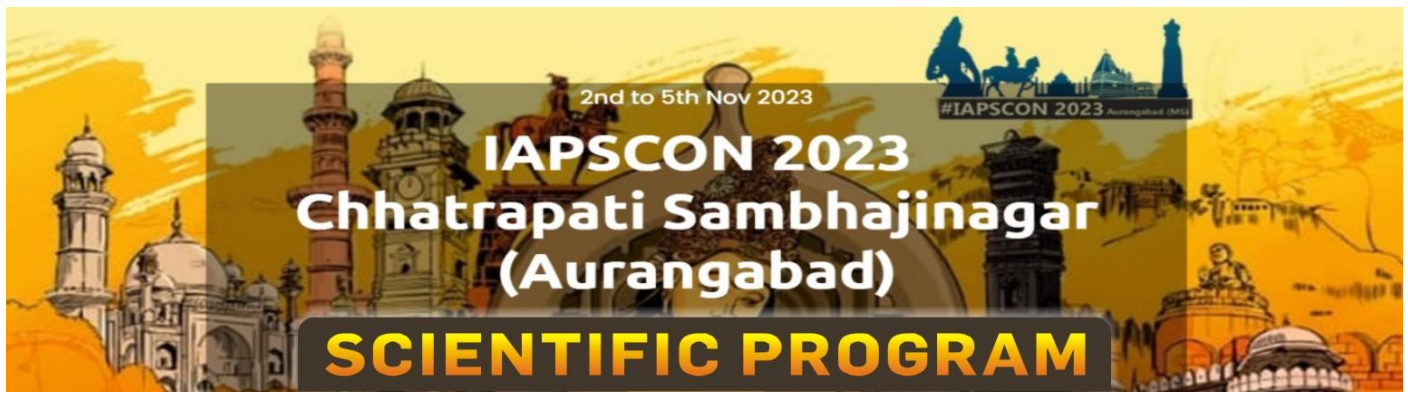

POSTER PRESENTATIONS

Posters are to be created in the form of a 5 Slide PowerPoint Presentation (*Total Slides - including title slide, aims/study design, results, discussion and conclusions MUST NOT EXCEED 5 slides*). Please **DO NOT** include videos, transitions, animations, voice over etc. These presentations should be converted to a PDF file and be available for emailing and ONLINE display (viewing on your personal mobile device or PC).

NOTE:

- Link for uploading posters: [Upload your POSTER Presentation \(PDF\)](#) [🔗 Click here]
- Add this note: in case of difficulty in uploading the poster, please contact **ABHIJIT KULKARNI** on **7058999777**

G. I. SURGERY

Sl. No.	Abstract/Code No.	Title of the Abstract	Presenter's Details
1.	6G	Small bowel volvulus with large mesenteric defect in pediatric patient : An unusual presentation of acute abdomen	Rohit Mittal Vinita Chaturvedi, Neeraj Tuteja Swai Man Singh Medical College, Jaipur, Rajasthan
2.	9G	Idiopathic double-site intussusception in an infant: Historical perspective with a review of pertinent literature	Monish Raj Rahul Gupta, Arvind K Shukla, Ramesh Tanger Swai Man Singh Medical College, Jaipur, Rajasthan
3.	12G	Diabetic keto-acidosis with colonic necrosis and perforation peritonitis - Report of a rare case with review of literature	Rohit Kapoor Sunita Singh, Mritunjay Kumar, Rini Dixit All India Institute Of Medical Sciences (AIIMS), Raebareli, Uttar Pradesh
4.	13G	A Large Inflammatory Fibroid Polyp of jejunum: Very difficult to diagnosis in pediatric patient with unusual presentation	Ashok Kumar Chopra Vinita Chaturvedi Swai Man Singh Medical College, Jaipur, Rajasthan
5.	14G	Rare causes of intestinal obstruction in pediatric population	Priya Shalini Lakra A.K. Singh, S.S. Sahu, A. Ranjan, H. Birua Rajendra Institute Of Medical Sciences, Ranchi, Jharkhand
6.	18G	The Lost Sibling: A Rare case report of Fetus in fetu	Ratendra Singh Rahul Gupta , Pradeep Gupta Swai Man Singh Medical College, Jaipur, Rajasthan
7.	24G	Intraluminal ectopic gastric mucosa: Rare cause of melena	Pattu Pogula Jagadish Vishesh Jain, Sandeep Agarwala, Rakesh Kumar, Lavleen Singh, Shamim Ahmed Shamin, Prabudh Goel, Anjan Dhua, Devendra K Yadav All India Institute Of Medical Sciences, New Delhi

8.	31G	Omental Cyst how to diagnose	Vijai Datta Upadhyaya Pujana K, Basant Kumar, Tarun Kumar <i>Sanjay Gandhi Post Graduate Institute Of Medical Sciences, Lucknow , Uttar Pradesh</i>
9.	35G	Disconnected Pancreatic duct syndrome in Children: A case series	Sugandha Agarwal Nellai Krishnan, Sampreeti Mukherjee, Anjan Kr Dhua, Sachit Anand, Devendra Kr. Yadav, Minu Bajpai, Rohan Malik <i>All India Institute Of Medical Sciences, New Delhi</i>
10.	37G	Moore Type-2 Duodenojejunal AV Malformation in an Infant with Recurrent GI Bleed - A Case Report	Nidhi S Patil Kulkarni K, Anjan Kr Dhua, Jain V, Goel P, Yadav D K, Agrawal S, Malik Rohan <i>All India Institute Of Medical Sciences, New Delhi</i>
11.	39G	A rare case of isolated Congenital microgastria	Ganesuni Sidharth Amit Kumar Sinha, Gaurav Shandilya, Bijay Kumar Suman <i>All India Institute Of Medical Sciences, Patna, Bihar</i>
12.	42G	Mucus blocking fistula – Not so rare	Bhanu Khokhar Pinaki R. Debnath, Amita Sen, Atul Kumar Meena, Vijay Kundal, Shalu Shah, Tanmay Anand, Rishabh Patel, Babita Chhetri, A L Shabnoor, Supriya Kumari <i>Atal Bihari Vajpayee Institute Of Medical Sciences & Ram Manohar Lohia Hospital, New Delhi</i>
13.	46G	Meckel's Diverticulum : Timely and tailored approach	Kriti Mittal Satish Kumar Aggarwal, Chandrika Kalagotla, Garvita, Varsha Verma, Shubham, Clovey Singhal <i>Sir Ganga Ram Hospital, Delhi</i>
14.	52G	Gastric teratoma in infancy: Our experience with 5 cases	Manita Tamang Aditya Manekar, Manoj Kumar Mohanty, Subrat Kumar Sahoo, Bikasha Bihary Tripathy, Santosh Mahallik, Mukund Sable, Sonali Mohapatra, Debasish Sahoo <i>All India Institute Of Medical Science, Bhubaneswar, Odisha</i>
15.	54G	Intestinal malrotation in older children is more missed than found - Case series of five consecutive cases	Tanvir Roshan Khan Shriekesh Singh, Anand Dixit, Saurabh Srivastav <i>Dr. Ram Manohar Lohia Institute Of Medical Sciences, Lucknow, Uttar Pradesh</i>
16.	58G	Laparoscopic fundoplication in small infants: Our experience	Ananya Kapoor Manish Pathak <i>All India Institute Of Medical Sciences, Jodhpur, Rajasthan</i>
17.	59G	Foreign Body(FB) retrieval: To do or not to do	Kriti Mittal Alpana Prasad, Chandrika Kalagotla, Garvita Singh, Varsha Verma, Shubham, Clovey Singhal <i>Sir Ganga Ram Hospital, Delhi</i>
18.	61G	Unusual presentation of Rapunzel syndrome.. recurrent intussusception and gastric intestinal bezoar managed by laparoscopic assisted retrieval	Satish Kumar K. V. Asha Thomas, Rachel, Nisha Girish <i>Bangalore Baptist Hospital, Bengaluru, Karnataka</i>
19.	253G	Colonic Atresia - A Rare entity	Ankur Deshwali Maneesh Joleya, RM Shukla, BK Lahoti, Manoj Joshi, SS Sharma, AK Laddha, Pooja Tiwari, Vinod Raj <i>MGMMC, Indore, Madhya Pradesh</i>



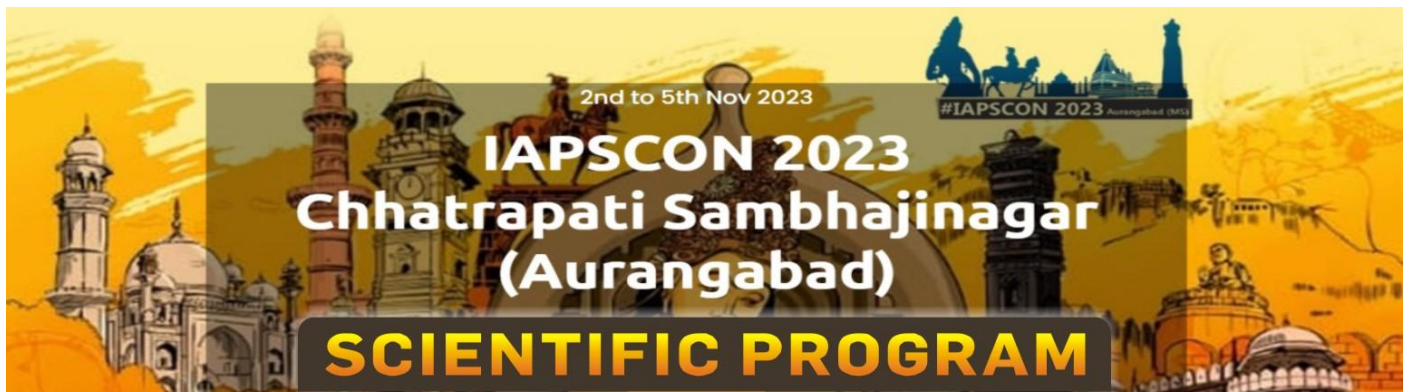

POSTER PRESENTATIONS

Posters are to be created in the form of a 5 Slide PowerPoint Presentation (*Total Slides - including title slide, aims/study design, results, discussion and conclusions MUST NOT EXCEED 5 slides*). Please **DO NOT** include videos, transitions, animations, voice over etc. These presentations should be converted to a PDF file and be available for emailing and ONLINE display (viewing on your personal mobile device or PC).

NOTE:

- Link for uploading posters: [Upload your POSTER Presentation \(PDF\)](#) [👉 Click here]
- Add this note: in case of difficulty in uploading the poster, please contact **ABHIJIT KULKARNI** on **7058999777**

MISCELLANEOUS

Sl. No.	Abstract/Code No.	Title of the Abstract	Presenter's Details
1.	84M	Type-II NSTI with secondary fulminant fungal pneumonia in an infant	Ankit Kasundra Amit Gupta, Sujeet Kumar, Reyaz Ahmad <i>All India Institute Of Medical Sciences, Bhopal, Madhya Pradesh</i>
2.	88M	Should we do ultrasonography in undescended testis?	Gaurav Jha Mamta Sengar, Vivek Manchanda, Ankur Bhardwaj <i>Chacha Nehru Bal Chikitsalaya, Delhi</i>
3.	90M	Vaginal Atresia - Management options	K. R. Reshma Beena S. V, Aravind C. S, Liya Joseph, Nidhi T. R., Sethunath S. S. <i>Government Medical College, Trivandrum, Kerala</i>
4.	92M	Double Trouble	Ashwin Rajkumar J. Prakash Agarwal, Madhu R., Jegadeesh, Selvapriya <i>Sri Ramachandra Institute Of Higher Education And Research, Chennai, Tamilnadu</i>
5.	96M	A Challenging Encounter: Cold Abscess Staphylococcus Infection with Neck Swelling Unveiling a Possible Immunodeficiency Connection	Sauradeep Dey Mamta Sengar, Niyaz Khan, Vivek Manchanda, Arpita Chattopadhyay, Ashvin R. Damdoo, Ankur Bharadwaj <i>Chacha Nehru Bal Chikitsalaya, Delhi</i>
6.	99M	Extensive corrosive stricture of esophagus: Can esophageal replacement be avoided??	Shubham Alpana Prasad, Chandrika Kalgotla, Garvita Singh, Varsha Verma, Kriti Mittal, Clovey Singhal <i>Sir Gangaram Hospital, New Delhi</i>
7.	100M	Unusual presentations of teratoma - Report of two cases	Piyush Kumar Nitin Pant, Anand Pandey, Sudhir Singh, J.D Rawat <i>King George's Medical University Lucknow, Uttar Pradesh</i>

8.	101M	Extracorporeal testicular ectopia through femoral region: a variant of scrotoschisis - A rarity	B. Keerthana Shreyas Dudhani, Bijay Kumar Suman, Amit Kumar, Amit Kumar Sinha <i>All India Institute Of Medical Sciences, Patna, Bihar</i>
9.	102M	Blue rubber bleb nevus syndrome – An Uncommon entity	Chimmani Sai Kiran J K Mahajan, Komal Aggarwal, Shailesh Solanki <i>Postgraduate Institute Of Medical Education And Research, Chandigarh</i>
10.	105M	Congenital midline cervical cleft - A rare anomaly requiring a unique surgical approach	Shital Narendra Bhaire Dasmit Singh Khokar, Dhvani Shah, Aamer Iqbal, Abhay Joglekar <i>Byramjee Jeejeebhoy Medical College And Sassoon General Hospital, Pune, Maharashtra</i>
11.	109M	A rare case of Fetus in Fetu : A Mature Cystic Teratoma	Manita Tamang Aditya A, Manekar, Manoj Kumar Mohanty, Bikash B Tripathy, Subrat Kumar Sahoo <i>All India Institute Of Medical Sciences, Bhubaneswar, Odisha</i>
12.	115M	CLOVES Congenital lipomatous overgrowth with associated vascular malformation	Josy Thomas Jai Kumar Mahajan, Khyati Kiran, Janap Reddy <i>Postgraduate Institute Of Medical Education And Research, Chandigarh</i>
13.	117M	Parosteal lipoma of ribs in a child: A rare case report	Manita Tamang Santosh Mahallik, Manoj Kumar Mohanty, Aditya A Manekar, Bikasha B Tripathy, Subrat K Sahoo <i>All India Institute Of Medical Sciences, Bhubaneswar, Odisha</i>
14.	119M	Multiple Bowel perforations due to accidental toothpick ingestion - A rare case report	Saurabh Srivastav Tanveer Roshan Khan, Srikesh Singh, Anand Krishna Dixit <i>Dr Rammanohar Lohia Institute Of Medical Sciences, New Delhi</i>
15.	120M	Patent Vitello-intestinal Duct with Patent Urachus: A rare combination	Sourav Jana Shreyas Dudhani, B Keerthana <i>All India Institute Of Medical Sciences, Patna, Bihar</i>
16.	121M	Bilateral duplex renal system and lipomeningomyelocele: A rare association	Sourav Jana Shreyas Dudhani, B Keerthana <i>All India Institute Of Medical Sciences, Patna, Bihar</i>



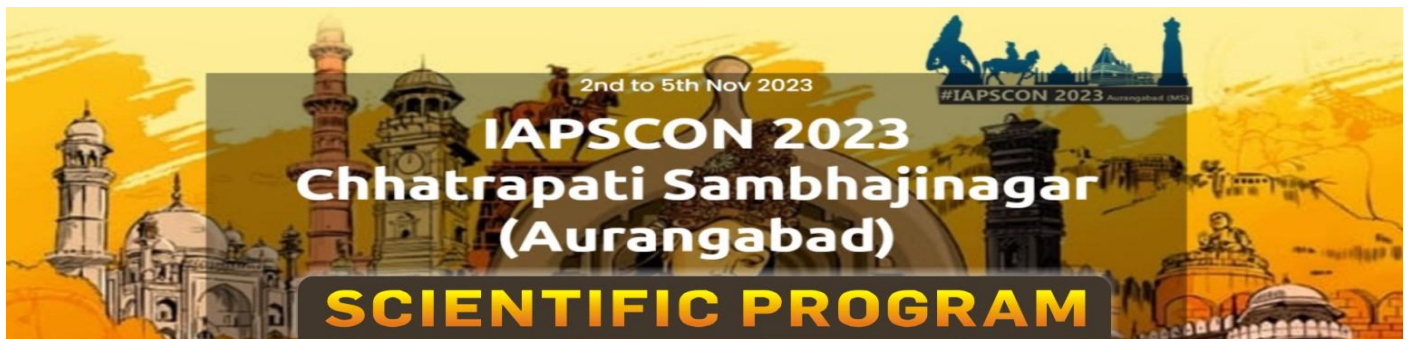

POSTER PRESENTATIONS

Posters are to be created in the form of a 5 Slide PowerPoint Presentation (*Total Slides - including title slide, aims/study design, results, discussion and conclusions MUST NOT EXCEED 5 slides*). Please **DO NOT** include videos, transitions, animations, voice over etc. These presentations should be converted to a PDF file and be available for emailing and ONLINE display (viewing on your personal mobile device or PC).

NOTE:

- Link for uploading posters: [Upload your POSTER Presentation \(PDF\)](#) [🔗 Click here]
- Add this note: in case of difficulty in uploading the poster, please contact **ABHIJIT KULKARNI** on **7058999777**

ONCOLOGY

Sl. No.	Abstract/Code No.	Title of the Abstract	Presenter's Details
1.	142 O	Neuroblastoma with unusual site of metastasis	Saptarshi Poddar <i>Institute Of Post Graduate Medical Education And Research, Kolkata, West Bengal</i>
2.	144 O	The guiding light in darkness: Importance of AFP in early detection of Hepatoblastoma recurrence / residual tumour	Sampreeti Mukherjee Vishesh Jain, Anjan Dhua, Devasenathipathy Kandasamy, Manisha Jana, Rakesh Kumar, Sameer Bakhshi, Sandeep Agarwala <i>All India Institute Of Medical Sciences, New Delhi</i>
3.	146 O	Case Report- Congenital perineal mass with genitourinary anomalies	Sheetal Uttaray C Goswami, Vishesh Jain, Devasenathipathy, Manisha Jana, Priyanka, Rajni Yadav, Sandeep Agarwala <i>All India Institute Of Medical Sciences, New Delhi</i>
4.	149 O	Unusual Presentation of Retroperitoneal Teratoma	Neha Masrani Shravya Shetty, Suraj Gandhi, Neha Sisodiya Shenoy, Hemanshi Shah <i>Topiwala National Medical College And Nair Hospital, Mumbai, Maharashtra</i>
5.	150 O	Melanotic neuroectodermal tumor of infancy : A rare case to report	Priyanka Warde Rakesh Joshi, Jaishree Ramji <i>B. J. Medical College, Civil Hospital, Ahmedabad, Gujarat</i>
6.	158 O	Paratesticular malignant ectomesenchymoma (MEM) in infancy – A case report	Siddhi Sanglikar Arka Banerjee, Pradnya S. Bendre <i>Bai Jerbai Wadia Hospital For Children, Mumbai, Maharashtra</i>
7.	163 O	Bilateral synchronous robotic assisted adrenalectomies in a patient of bilateral pheochromocytoma and VHL disease - A Rewarding approach	Ashitosh Pokharkar Sujit Chowdhary <i>Apollo Hospitals, Delhi</i>



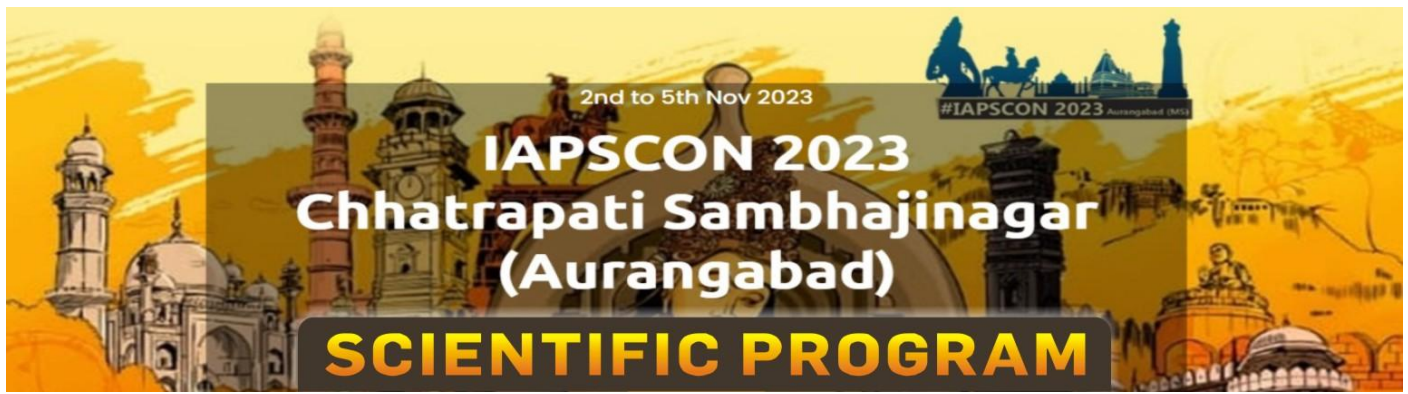

POSTER PRESENTATIONS

Posters are to be created in the form of a 5 Slide PowerPoint Presentation (*Total Slides - including title slide, aims/study design, results, discussion and conclusions MUST NOT EXCEED 5 slides*). Please **DO NOT** include videos, transitions, animations, voice over etc. These presentations should be converted to a PDF file and be available for emailing and ONLINE display (viewing on your personal mobile device or PC).

NOTE:

- Link for uploading posters: [Upload your POSTER Presentation \(PDF\)](#) [👉 Click here]
- Add this note: in case of difficulty in uploading the poster, please contact **ABHIJIT KULKARNI** on **7058999777**

UROLOGY

Sl. No.	Abstract/Code No.	Title of the Abstract	Presenter's Details
1.	200U	Preservation of colonic pouch for bladder augmentation in girls with congenital pouch colon	Chandra Vibhash Subhasis Roy Choudhury, Pratap Singh Yadav, Rajiv Chaddha, Kanu Kapoor <i>Lady Hardinge Medical College & Associated Kalawati Saran Children Hospital, New Delhi</i>
2.	214U	Diagnostic and management challenges in Cloaca: Our experience with eleven cases	Chandrika Kalagotla Satish Kumar Aggarwal, Garvita Singh, Varsha Verma, Kriti Mittal, Shubham <i>Sir Ganga Ram Hospital, New Delhi</i>
3.	187U	Renal impairment and its risk factors in children with PUV- JIPMER experience	Naseera Koya Bibekanand Jindal, Bikash Kumar Naredi, Sriram Krishnamurthy, Jayaprakash Sahoo <i>Jawaharlal Post Graduate Medical Education And Research, Pondicherry</i>
4.	181U	Analysis of the efficacy of elastography in comparison with renal nuclear scan for unilateral pelvi-ureteric junction obstruction	Anand Pandey Nirpex Tyagi, Anit Parihar, Shashwat Verma, Nitin Pant, Piyush Kumar, Sudhir Singh, Jiledar Rawat <i>King George's Medical University, Lucknow, Uttar Pradesh</i>
5.	206U	Lead better Politano technique for the treatment of VUR: Technical modifications and Outcomes	Clovey Singhal Satish K. Aggarwal, Chandrika Kalagotla, Garvita Singh, Varsha Verma, Kriti Mittal, Shubham <i>Sir Ganga Ram Hospital, New Delhi</i>
6.	194U	Is ultrasonography a useful tool for screening complete androgen insensitivity syndrome in prepubertal females with inguinal hernia?	Nidhi S Patil Yadav D K, Jana M, Agarwala S, Jain V, Dhua A, Goel P, Anand S <i>All India Institute Of Medical Sciences, New Delhi</i>

7.	185U	Ipsilateral scrotal fullness - A surrogate indicator for testicle location in unilateral impalpable undescended testis	Sugandha Agarwal Vishesh Jain, Prabudh Goel, Anjan Kumar Dhua, Sandeep Agarwala, Sachit Anand, Devendra Kumar Yadav, Manisha Jana <i>All India Institute Of Medical Sciences, New Delhi</i>
8.	186U	Assessment of the socio-demographic profile of Individuals with Disorders of Sexual Development and psycho-social concerns	Lucky Gupta Lucky Gupta <i>All India Institute Of Medical Sciences, Vijaypur, Jammu, Jammu & Kashmir</i>
9.	238U	To study different case scenarios for better management of the patient with Wilms' tumour	Priya Singh Yogesh Kumar Sarin <i>Lady Hardinge Medical College, New Delhi</i>
10.	212U	Pelvis Lost And Regained- Functional Recoverability Post Pyeloplasty in Children with PUJO and Poor Function Kidneys - An Institutional Retrospective Analysis	M. P. Divakar R. Rengarajan, S. Prabakaran, V. Muthulingam, L. Senthil Kumar, K. Srinivasan, S. Jayaprakash <i>Coimbatore Medical College Hospital, Coimbatore, Tamilnadu</i>
11.	221U	My innovations in hypospadias surgery	Sagar Jawale Sagar Jawale <i>Jawale Hospital, Jalgaon, Maharashtra</i>
12.	224U	Comparing safety and efficacy of contrast-enhanced ultrasound versus micturating cystourethrography: Evidences and Obstacles	Siddhi Sanglikar Pradnya S. Bendre <i>Bai Jerbai Wadia Hospital For Children, Mumbai</i>
13.	195U	Urogenital Trauma in children - A Case Series	Umashankar Palanistry Rengarajan, Prabakaran, Muthulingam, Senthilkumar, Srinivasan, Jayaprakash <i>Coimbatore Medical College Hospital, Coimbatore, Tamilnadu</i>
14.	207U	Obstructive Refluxive Megaureter - Dual pathology at Vesico-ureteric Junction is not so uncommon	Clovey Singhal Satish K. Aggarwal, Chandrika Kalagotla, Varsha Verma, Kriti Mittal, Shubham <i>Sir Ganga Ram Hospital, New Delhi</i>
15.	211U	Management of Concomitant PUJ obstruction and VUJ obstruction	Shubham Satish Kumar Aggarwal, Garvita Singh, Chandrika Kalgotla, Varsha, Kriti Mittal, Clovey Singhal <i>Sir Ganga Ram Hospital, New Delhi</i>
16.	217U	Non operative management of high grade renal trauma - Demography and outcome	Shreya Rai J K Mahajan, Shailesh Solanki, Muneer Abas Malik, Nitin James Peters, Akshay Saxena <i>Postgraduate Institute of Medical Education and Research, Chandigarh</i>
17.	241U	Transureteroureterostomy in children: A retrospective study	H Aneesh Shenoy Veerabhadra, Karthik S A <i>Bangalore Medical College and Research Institute, Bengaluru, Karnataka</i>
18.	243U	Role of Ureterocalycostomy compared to Re-do pyeloplasty in failed secondary PUJO.	Suvidha Lakshmi M Vinay Jadhav <i>Indira Gandhi Institute Of Child Health, Bengaluru, Karnataka</i>
19.	182U	Transverse Testicular Ectopia : A Rare Case Report	Vankam Aseesh Varma Neeraj Tuteja <i>Sawai Man Singh Medical College, Jaipur, Rajasthan</i>

20.	184U	An Uncommon Presentation of Urethral Duplication	Biswajit Mondal Biswajit Mondal <i>Institute Of Post Graduate Medical Education And Research, Seth Sukhlal Karnani Memorial Hospital, Kolkata, West Bengal</i>
21.	189U	Transverse Testicular Ectopia: A case report	Aboli Raghuvir Hukeri Aboli Raghuvir Hukeri <i>Government Medical College, Aurangabad, Maharashtra</i>
22.	215U	Bilateral peri-renal macrocystic lymphatic malformation in pediatric age-unusual presentation	B. Keerthana Bijay Kumar Suman, Ramjeevan Singh, Shreyas Dudhani, Amit Kumar Sinha <i>All India Institute Of Medical Sciences, Patna, Bihar</i>
23.	218U	Infantile Hypertrophic Pyloric Stenosis and Y duplication of Urethra with Ano-rectal Malformation	Vidyanand Deshpande Amit Lathoria <i>Synergy Hospital, Aurangabad, Maharashtra</i>
24.	219U	Perineal canal with renal duplication and triplication with bilateral ectopic ureteric orifices	Vidyanand Deshpande Satya Phani <i>Synergy Hospital, Aurangabad, Maharashtra</i>
25.	229U	Traumatic urethrovaginal fistula in children - Abdominoperineal repair	Josy Thomas Jai Kumar Mahajan, Shailesh Solanki, Muneer A Malik, Akshay Saxena (<i>Department Of Pediatric Radiology</i>) <i>Postgraduate Institute Of Medical Education And Research, Chandigarh</i>
26.	239U	Vesicoscopic bilateral Cohen's reimplantation in right renal duplex with VUR	Ananya Kapoor Manish Pathak <i>All India Institute Of Medical Sciences, Jodhpur, Rajasthan</i>
27.	240U	Acquired recto-urethral fistula in a case of posterior urethral valve (PUV) - A rare complication and its management	Mamta Sengar Parveen K Maan, Vivek Manchanda, Ankur Bharadwaj <i>Chacha Nehru Bal Chikitsalaya, Delhi</i>